

Kardiologischer Befundbogen

Mobile Ultraschallpraxis für Kleintiere
Dr. Ulrike Depken

Test

Tierhalter TK Berger 24.07.18, Müller

Helgrid

Patient Id Duke

Alter 1

05/08/2016

0.0 cm

Gewicht 12.0 kg

Geschlecht

Datum 24/07/2018

unters. Arzt Name

BSA 0.52 m²

BD

Praxisname Dr. Ulrike Depken

Image 1

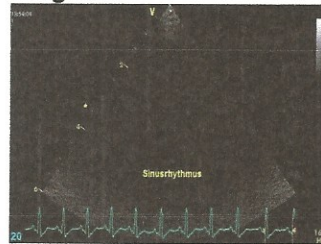

Image 2



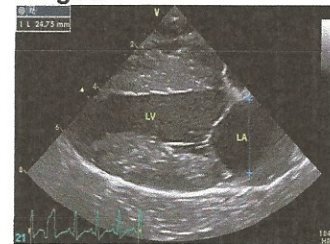

Image 3



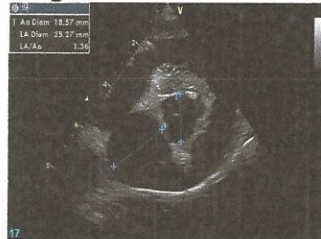

Image 4



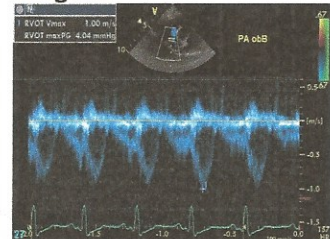

2D-Messungen

Ao Diam	18.57 mm
LA Diam	25.27 mm
LVLd A4C	4.5 cm
LVEDV MOD A4C	18 ml
LVLs A4C	4.3 cm
LVESV MOD A4C	11 ml

2D Parameter

LA/Ao	1.36
LVEF MOD A4C	40 %
SV MOD A4C	7 ml

M-Mode

IVSd	9.93 mm
LVIDd	32.41 mm
LVPWd	6.42 mm
IVSs	13.43 mm
LVIDs	20.15 mm
LVPWs	12.26 mm

M-Mode Parameter

EDV (Teich)	42 ml
ESV (Teich)	13 ml
EF (Teich)	69 %
%FS	38 %
SV (Teich)	29 ml
LVIDd-Index	1.561
LVIDs-Index	0.921

LV Volumenmessungen

LVLd A4C	4.5 cm
LVEDV MOD A4C	18 ml
LVLs A4C	4.3 cm
LVESV MOD A4C	11 ml

Parameter

LVEF MOD A4C	40 %
SV MOD A4C	7 ml

Print Date: 24.07.2018

Mitralklappenmessung

Ao Diam	18.57 mm
LA Diam	25.27 mm
LVLd A4C	4.5 cm
LVEDV MOD A4C	18 ml
LVLs A4C	4.3 cm
LVESV MOD A4C	11 ml
IVSd	9.93 mm
LVIDd	32.41 mm
LVPWd	6.42 mm
IVSs	13.43 mm
LVIDs	20.15 mm
LVPWs	12.26 mm
AV Vmax	1.67 m/s
AV maxPG	11.09 mmHg
RVOT Vmax	1.00 m/s
RVOT maxPG	4.01 mmHg

Mitralklappenparameter**Trikuspidalklappenmessungen****Trikuspidalklappenparameter****Zusammenfassung**

Diagnose: kein Hinweis auf Herzerkrankung, Flüsse laminar Ao: 1,67 m/s; PA: 1 m/s

Datum 24/07/2018**ULI**.....
(sonographer)

(physician)

24/07/2018

Print Date: 24.07.2018